Bild-Detail:

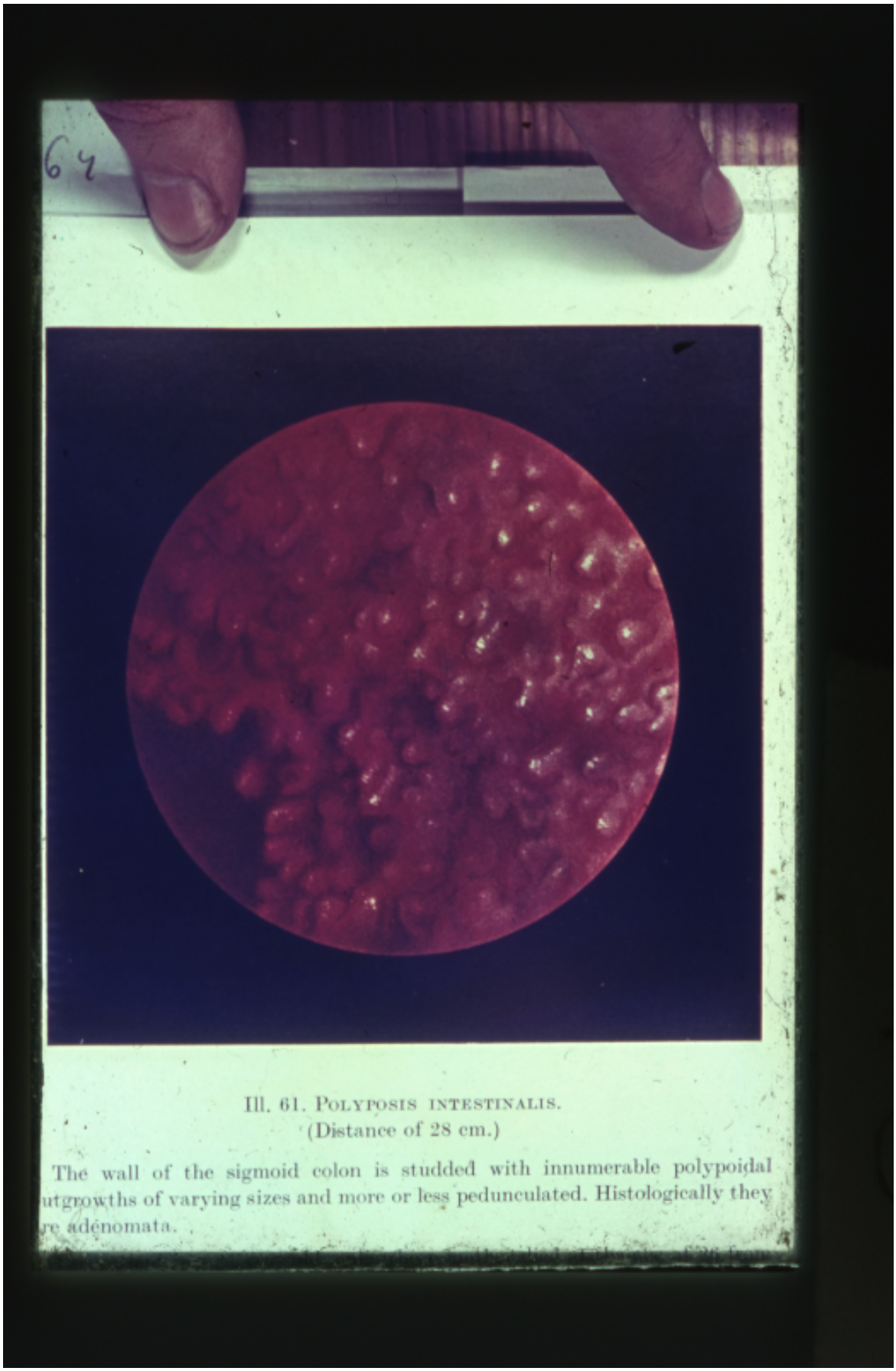

Ill. 61. Polyposis intestinalis.
(Distance of 28 cm.)

The wall of the sigmoid colon is studded with innumerable polypoidal utgrowths of varying sizes and more or less pedunculated. Histologically they re adenomata.